

3-1-2015

## Baraitser-Winter cerebrofrontofacial syndrome: Delineation of the spectrum in 42 cases

Alain Verloes  
*Hôpital Robert-Debré AP-HP*

Nataliya Di Donato  
*Medizinische Fakultät Carl Gustav Carus*

Julien Masliah-Planchon  
*Hôpital Robert-Debré AP-HP*

Marjolijn Jongmans  
*Radboud University Medical Center*

Omar A. Abdul-Raman  
*University of Mississippi Medical Center*

*See next page for additional authors*

Follow this and additional works at: <https://ir.lib.uwo.ca/paedpub>

---

### Citation of this paper:

Verloes, Alain; Di Donato, Nataliya; Masliah-Planchon, Julien; Jongmans, Marjolijn; Abdul-Raman, Omar A.; Albrecht, Beate; Allanson, Judith; Brunner, Han; Bertola, Debora; Chassaing, Nicolas; David, Albert; Devriendt, Koen; Eftekhari, Pirayeh; Drouin-Garraud, Valérie; Faravelli, Francesca; Faivre, Laurence; Giuliano, Fabienne; Guion Almeida, Leina; Juncos, Jorge; Kempers, Marlies; Eker, Hatice Koçak; Lacombe, Didier; Lin, Angela; Mancini, Grazia; Melis, Daniela; and Lourenço, Charles Marques, "Baraitser-Winter cerebrofrontofacial syndrome: Delineation of the spectrum in 42 cases" (2015). *Paediatrics Publications*. 1599.

<https://ir.lib.uwo.ca/paedpub/1599>

---

## Authors

Alain Verloes, Nataliya Di Donato, Julien Masliah-Planchon, Marjolijn Jongmans, Omar A. Abdul-Raman, Beate Albrecht, Judith Allanson, Han Brunner, Debora Bertola, Nicolas Chassaing, Albert David, Koen Devriendt, Pirayeh Eftekhari, Valérie Drouin-Garraud, Francesca Faravelli, Laurence Faivre, Fabienne Giuliano, Leina Guion Almeida, Jorge Juncos, Marlies Kempers, Hatice Koçak Eker, Didier Lacombe, Angela Lin, Grazia Mancini, Daniela Melis, and Charles Marques Lourenço

## ARTICLE

# Baraitser–Winter cerebrofrontofacial syndrome: delineation of the spectrum in 42 cases

Alain Verloes<sup>\*1,2</sup>, Nataliya Di Donato<sup>3</sup>, Julien Masliah-Planchon<sup>1</sup>, Marjolijn Jongmans<sup>4</sup>, Omar A Abdul-Raman<sup>5</sup>, Beate Albrecht<sup>6</sup>, Judith Allanson<sup>7</sup>, Han Brunner<sup>4</sup>, Debora Bertola<sup>8</sup>, Nicolas Chassaing<sup>9</sup>, Albert David<sup>10</sup>, Koen Devriendt<sup>11</sup>, Pirayeh Eftekhari<sup>12</sup>, Valérie Drouin-Garraud<sup>13</sup>, Francesca Faravelli<sup>14</sup>, Laurence Faivre<sup>15</sup>, Fabienne Giuliano<sup>16</sup>, Leina Guion Almeida<sup>17</sup>, Jorge Juncos<sup>18</sup>, Marlies Kempers<sup>4</sup>, Hatice Koçak Eker<sup>19</sup>, Didier Lacombe<sup>20</sup>, Angela Lin<sup>21</sup>, Grazia Mancini<sup>22</sup>, Daniela Melis<sup>23</sup>, Charles Marques Lourenço<sup>24</sup>, Victoria Mok Siu<sup>25</sup>, Gilles Morin<sup>26</sup>, Marjan Nezarati<sup>27</sup>, Malgorzata JM Nowaczyk<sup>28</sup>, Jeanette C Ramer<sup>29</sup>, Sara Osimani<sup>1</sup>, Nicole Philip<sup>30</sup>, Mary Ella Pierpont<sup>31</sup>, Vincent Procaccio<sup>32</sup>, Zeichi-Seide Roseli<sup>17</sup>, Massimiliano Rossi<sup>33</sup>, Cristina Rusu<sup>34</sup>, Yves Sznajer<sup>35</sup>, Ludivine Templin<sup>30</sup>, Vera Uliana<sup>36</sup>, Mirjam Klaus<sup>37</sup>, Bregje Van Bon<sup>4</sup>, Conny Van Ravenswaaij<sup>38</sup>, Bruce Wainer<sup>39</sup>, Andrew E Fry<sup>40</sup>, Andreas Rump<sup>3</sup>, Alexander Hoischen<sup>4</sup>, Séverine Drunat<sup>1</sup>, Jean-Baptiste Rivière<sup>14,41</sup>, William B Dobyns<sup>41</sup> and Daniela T Pilz<sup>40</sup>

Baraitser–Winter, Fryns–Aftimos and cerebrofrontofacial syndrome types 1 and 3 have recently been associated with heterozygous gain-of-function mutations in one of the two ubiquitous cytoplasmic actin-encoding genes *ACTB* and *ACTG1* that encode  $\beta$ - and  $\gamma$ -actins. We present detailed phenotypic descriptions and neuroimaging on 36 patients analyzed by our group and six cases from the literature with a molecularly proven actinopathy (9 *ACTG1* and 33 *ACTB*). The major clinical anomalies are striking dysmorphic facial features with hypertelorism, broad nose with large tip and prominent root, congenital non-myopathic ptosis, ridged metopic suture and arched eyebrows. Iris or retinal coloboma is present in many cases, as is sensorineural deafness. Cleft lip and palate, hallux duplex, congenital heart defects and renal tract anomalies are seen in some cases. Microcephaly may develop with time. Nearly all patients with *ACTG1* mutations, and around 60% of those with *ACTB* mutations have some degree of pachygyria with anteroposterior severity gradient, rarely lissencephaly or neuronal heterotopia. Reduction of shoulder girdle muscle bulk and progressive joint stiffness is common. Early muscular involvement, occasionally with congenital arthrogyposis, may be present. Progressive, severe dystonia was seen in one family. Intellectual disability and epilepsy are variable in severity and largely correlate with CNS anomalies. One patient developed acute lymphocytic leukemia, and another a cutaneous lymphoma, indicating that actinopathies may be cancer-predisposing disorders. Considering the multifaceted role of actins in cell physiology, we hypothesize that some clinical manifestations may be partially mutation specific. Baraitser–Winter cerebrofrontofacial syndrome is our suggested designation for this clinical entity.

*European Journal of Human Genetics* (2015) 23, 292–301; doi:10.1038/ejhg.2014.95; published online 23 July 2014

<sup>1</sup>Department of Genetics, APHP-Robert DEBRE University Hospital, and Paris-Diderot University, Paris, France; <sup>2</sup>INSERM UMR 1141, Hôpital Robert DEBRE, Paris, France; <sup>3</sup>Institute for Clinical Genetics, Faculty of Medicine Carl Gustav Carus, Dresden, Germany; <sup>4</sup>Radboud University Medical Centre, Nijmegen, The Netherlands; <sup>5</sup>Department of Pediatrics, University of Mississippi Medical Center, Jackson, MS, USA; <sup>6</sup>Institut für Humangenetik, Universitätsklinikum Essen, Essen, Germany; <sup>7</sup>Children's Hospital of Eastern Ontario, Ottawa, Canada; <sup>8</sup>Hospital das Clínicas da Faculdade de Medicina da Universidade and Instituto de Biociências da Universidade, São Paulo, Brazil; <sup>9</sup>Service de Génétique Médicale, Purpan University Hospital, Toulouse, France; <sup>10</sup>Service de Génétique Médicale, University Hospital, Nantes, France; <sup>11</sup>Department of Genetics, University Hospital Gasthuisberg, Leuven, Belgium; <sup>12</sup>Department of Hematology, APHP Lariboisière Hospital, Paris, France; <sup>13</sup>Service de Génétique Médicale, University Hospital, Rouen, France; <sup>14</sup>Dipartimento di Genetica Medica, Ospedale Galliera, Genova, Italy; <sup>15</sup>Service de Génétique Médicale, University Hospital, Dijon, France; <sup>16</sup>Service de Génétique Médicale, University Hospital, Nice, France; <sup>17</sup>Department of Clinical Genetics, Hospital of Rehabilitation of Craniofacial Anomalies (HRAC), University of São Paulo, Bauru, Brazil; <sup>18</sup>Department of Neurology, Emory University School of Medicine, Atlanta, GA, USA; <sup>19</sup>Department of Medical Genetics, Dr Faruk Sükan Maternity and Children's Hospital, Konya, Turkey; <sup>20</sup>Service de Génétique Médicale, University Hospital, Bordeaux, France; <sup>21</sup>Medical Genetics Unit, Massachusetts General Hospital, Boston, MA, USA; <sup>22</sup>Erasmus Medical Center, Rotterdam, The Netherlands; <sup>23</sup>Dipartimento di Pediatria, Università Federico II, Naples, Italy; <sup>24</sup>Clinics Hospital of Ribeirão Preto, University of Sao Paulo, Sao Paulo, Brazil; <sup>25</sup>Schulich School of Medicine and Dentistry, University of Western Ontario, London, Ontario, Canada; <sup>26</sup>Service de Génétique Médicale, University Hospital, Amiens, France; <sup>27</sup>North York General Hospital, Toronto, Ontario, Canada; <sup>28</sup>McMaster University, Hamilton, Ontario, Canada; <sup>29</sup>Department of Pediatrics, Pennsylvania State University, Hershey, PA, USA; <sup>30</sup>Service de Génétique Médicale, La Timone University Hospital, Marseille, France; <sup>31</sup>Department of Pediatrics and Ophthalmology, University of Minnesota Medical Center, Minneapolis, MN, USA; <sup>32</sup>Genetic Department, University Hospital, Angers, France; <sup>33</sup>Service de Génétique Médicale, University Hospital, Lyon, France; <sup>34</sup>Department of Genetics, University Hospital, Iasi, Romania; <sup>35</sup>Service de Génétique Médicale, St Luc University Hospital, Brussels, Belgium; <sup>36</sup>Dipartimento di Genetica Medica, Ospedale Galliera, Genova, Italy; <sup>37</sup>Mitteldeutscher Praxisverbund Humangenetik, Dresden, Germany; <sup>38</sup>Department of Genetics, University Hospital, Groningen, The Netherlands; <sup>39</sup>Office of the Chief Medical Examiner, City and County of San Francisco, CA, USA; <sup>40</sup>Institute of Medical Genetics, University Hospital of Wales, Cardiff, UK; <sup>41</sup>Seattle Children's Hospital, Seattle, WA, USA

\*Correspondence: Professor A Verloes, Département de Génétique, CHU Robert DEBRE, 48 boulevard SERURIER, 75019 Paris, France. Tel: +33 1 40 03 53 06; Fax: +33 1 40 03 22 77; E-mail: alain.verloes@rdb.aphp.fr

Received 8 December 2013; revised 5 April 2014; accepted 30 April 2014; published online 23 July 2014

## INTRODUCTION

## Background

Baraitser–Winter malformation syndrome (BWMS), characterized by short stature, hypertelorism, bilateral ptosis, ocular colobomata, metopic ridging and agyria/pachygyria, was delineated in 1988.<sup>1</sup> Three patients were described in the original paper.<sup>1</sup> The two siblings reported in this article probably did not have the BWMS, based on our current knowledge, but patient 3 (patient A2) had the typical facial features and pachygyria was subsequently reported in this child by Jeanette Ramer, who reported several other patients<sup>2,3</sup> (patients B3, B17 and A3). She emphasized the metopic ridging and included cerebral anomalies in the definition of BWMS. An apparently distinct entity was reported in 2000 in two patients with

ptosis, a large nose, webbed neck, frontal pachygyria and limited joint extension,<sup>4</sup> defined as Fryns–Aftimos syndrome (FA). On the basis of a review of several case reports, Robin Winter delineated three craniofrontofacial syndromes (CFF) for a series of patients with frontonasal dysmorphism, dysplastic ears and central nervous system (CNS) anomalies.<sup>5</sup> CFF1 was associated with periventricular nodular heterotopia and agenesis of the corpus callosum. CFF2 had dilated Virchow–Robin spaces, but no migration defects. CFF3 was defined by the absence of heterotopia and of abnormal Virchow–Robin spaces, but presence of pachygyria. Winter noted: ‘there does seem to be considerable overlap between the three groups [of CFF] suggesting a common embryological pathway, if not allelic mutations’. CFF3 was a heterogeneous group, encompassing several reports of

**Table 1** Molecular pathology of BWCFF syndrome, sorted by amino acid position

Pt #	Gene	c.Mutation	p.Mutation	Reference (molecular data)	
				or ClinVar accession	Reference (clinical data)
B2	ACTB	c.34A>G	p.Asn12Asp	Patient LP98-085 in <sup>7</sup>	—
B11	ACTB	c.34A>C	p.Asn12His	ClinVar SCV000148633	—
B17	ACTB	?	p.Gln59Arg	NA	Patient 1 in <sup>3</sup>
B3	ACTB	c.193C>G	p.Leu65Val	Patient LP90-050 in <sup>7</sup>	Patient 2 in <sup>3</sup> [
B33	ACTB	c.193C>T	p.Leu65Phe	ClinVar SCV000148634	—
B15	ACTB	c.209C>T	p.Pro70Leu	ClinVar SCV000148635	50
B23	ACTB	c.220G>A	<b>p.Gly74Ser</b>	Patient 2 in <sup>8</sup>	—
B29	ACTB	c.220G>A	<b>p.Gly74Ser</b>	ClinVar SCV000148636	—
B20	ACTB	c.224T>C	p.Ile75Thr	ClinVar SCV000148637	—
B16	ACTB	c.307G>C	p.Val103Leu	ClinVar SCV000148638	—
B31	ACTB	c.349G>A	p.Glu117Lys	Patient 1 <sup>9</sup> - ClinVar SCV000148639	—
B28	ACTB	c.356T>C	p.Met119Thr	ClinVar SCV000148640	—
B22	ACTB	c.359C>T	<b>p.Thr120Ile</b>	ClinVar SCV000148641	Patient 1 in <sup>8</sup>
B32	ACTB	c.359C>T	<b>p.Thr120Ile</b>	idem	41,42
B12	ACTB	c.446C>T	p.Thr149Ile	ClinVar SCV000148642	—
B26	ACTB	c.547C>T	<b>p.Arg183Trp</b>	Twin 1 in <sup>10,11</sup>	Twin 1 in <sup>10,11</sup>
B27	ACTB	c.547C>T	<b>p.Arg183Trp</b>	Twin 2 in <sup>10,11</sup>	Twin 2 in <sup>10,11</sup>
B6	ACTB	c.586C>T	<b>p.Arg196Cys</b>	Patient 61456 in <sup>7</sup>	—
B24	ACTB	c.586C>T	<b>p.Arg196Cys</b>	Patient 3 in <sup>8</sup>	40
B1	ACTB	c.586C>T	<b>p.Arg196Cys</b>	ClinVar SCV000148643	—
B18	ACTB	c.586C>T	<b>p.Arg196Cys</b>	idem	—
B19	ACTB	c.586C>T	<b>p.Arg196Cys</b>	idem	—
B30	ACTB	c.586C>T	<b>p.Arg196Cys</b>	idem	6
B21	ACTB	c.586C>A	<b>p.Arg196His</b>	ClinVar SCV000148644	—
B4	ACTB	c.587G>A	<b>p.Arg196His</b>	Patient 58248 in <sup>7</sup>	—
B5	ACTB	c.587G>A	<b>p.Arg196His</b>	Patient 59169 in <sup>7</sup>	—
B7	ACTB	c.587G>A	<b>p.Arg196His</b>	Patient LR04-173 in <sup>7</sup>	—
B8	ACTB	c.587G>A	<b>p.Arg196His</b>	Patient LR09-079 in <sup>7</sup>	—
B9	ACTB	c.587G>A	<b>p.Arg196His</b>	Patient 59169 in <sup>7</sup>	—
B10	ACTB	c.587G>A	<b>p.Arg196His</b>	Patient 11-11287 in <sup>7</sup>	Patient 1 in <sup>4</sup>
B13	ACTB	c.587G>A	<b>p.Arg196His</b>	Patient 11-10211 in <sup>7</sup>	—
B14	ACTB	c.611C>G	p.Ala204Gly	ClinVar SCV000148645	—
B25	ACTB	c.625G>A	p.Val209Leu	ClinVar SCV000148646	—
A1	ACTG1	c.359C>T	p.Thr120Ile	Patient 61458 in <sup>7</sup>	—
A4	ACTG1	c.404C>T	<b>p.Ala135Val</b>	ClinVar SCV000148640	—
A8	ACTG1	c.404C>T	<b>p.Ala135Val</b>	Patient LR 06-241 in <sup>7</sup>	—
A2	ACTG1	c.464C>T	<b>p.Ser155Phe</b>	Patient LP98-096 in <sup>7</sup>	Patient 3 in <sup>1</sup>
A5	ACTG1	c.464C>T	<b>p.Ser155Phe</b>	Patient 11-10857 in <sup>7</sup>	—
A9	ACTG1	c.464C>T	<b>p.Ser155Phe</b>	Patient LR04-298 in <sup>7</sup>	—
A7	ACTG1	c.608C>A	p.Thr203Lys	Patient 58431* in <sup>7</sup>	—
A6	ACTG1	c.760C>T	p.Arg254Trp	Patient LR03-033 in <sup>7</sup>	Patient 1 in <sup>51</sup>
A3	ACTG1	c.766C>T	p.Arg256Trp	Patient LP92-083 in <sup>7</sup>	Patient in addendum in <sup>3</sup>

Recurrent mutations are shown in bold for the p. code. Gene accession numbers. ACTB: NM\_001101.3; ACTG1: NM\_001199954.1. Protein accession numbers: human  $\beta$ -actin: AAA51567.1; human  $\gamma$ -actin: CAA27723.1.

patients with macroblepharon, eyelid coloboma, ear anomalies, macrostomia, coronal craniosynostosis, cortical atrophy and/or agenesis of the corpus callosum, amongst which Winter included FA cases. Recently, BWMS, FA and some patients with CFF3 were associated with missense mutations in one of the two ubiquitous cytoplasmic  $\beta$ - and  $\gamma$ -actin-encoding genes *ACTB* (7p22.1) and *ACTG1* (17q25.3)<sup>6–9</sup>

In this article, we discuss 42 patients with mutations in these genes with BWMS, FA or CFF. Having identified identical mutations in patients carrying a clinical diagnosis of BWMS, FA or CFF, we propose a unified designation: Baraitser–Winter cerebrofrontofacial syndrome (BWCF). Having identified identical mutations in patients carrying a clinical diagnosis of BWMS, FA or CFF, we propose a unified designation: Baraitser–Winter cerebrofrontofacial syndrome (BWCF).

## PATIENTS RECRUITMENT AND INCLUSION CRITERIA

Our study has been carried out in collaboration with clinicians from different countries. Some patients were reported before the discovery of the genes (see Table 1). Mutation analysis was performed using Sanger sequencing in four laboratories (initial research in Seattle and Nijmegen, routine in Paris and Dresden). We gathered 42 patients, including the 16 patients briefly reported in our first paper,<sup>7</sup> four newly published patients with mutations<sup>6,8,9</sup> and twins with an *ACTB* mutation, who developed dystonia in late childhood and died in their early twenties,<sup>10,11</sup> as, retrospectively, the diagnosis in these patients was compatible with BWCF (B26 and B27).

We have also identified several patients with BWCF-like phenotypes, in whom *ACTB* and *ACTG1* screening was negative. Considering the wide spectrum of features observed in these BWCF-like patients, and the lack of objective minimal criteria, we opted not to discuss this group.

## RESULTS

We identified 33 patients with *ACTB* and nine patients with *ACTG1* mutations (Table 1 and Figure 1). The clinical data are summarized in Table 2. Figures 2–4 illustrate the dysmorphology and Figure 5 the neuroimaging. Unpublished mutations have been submitted to the ClinVar database (<https://www.ncbi.nlm.nih.gov/clinvar/>).

## Craniofacial anomalies

Facial dysmorphism varies from mild to severe (Figures 2 and 3), which explains why actinopathies were previously divided into separate entities. The face is round and flat in infancy. This appearance may be enhanced by metopic ridging or trigonocephaly (26/40–65%), in association with relative hypoplasia of the malar regions. The median part of the face is broad with a wide nasal base and marked hypertelorism (39/41–95%). In severe cases, the face is reminiscent of frontonasal dysplasia (the ‘CFF variant’). With age there is an increasing fullness of the facial features, which contributes to the coarser appearance of BWCF patients in adulthood (the ‘FA variant’).

The nose is wide, short and upturned with a large, flat tip (35/41–85%), a thick columella and everted, thick nares. A median groove may be present in very severe cases (Figure 2, A7, B32). In profile, the nose is short, and the dorsum is often in line with the forehead. With time, the nasal root becomes even more prominent, but remains flat in its middle part. The nose itself increases in thickness. The philtrum is long and smooth (32/38–84%) and ends in a thin vermilion border. There is retrognathia, a pointed chin, a wide mouth with downturned corners and an everted lower lip, which may be secondary to retrognathia (17/39–44%). The palate is highly arched. Four patients had cleft lip and palate. The facial appearance evolves considerably over time (Figure 3).

Bilateral ptosis is almost universal (37/40–93%) and may require surgery. Patients have long, often downslanting palpebral fissures, with or without epicanthus or epicanthus inversus, which may resemble the ocular appearance in Kabuki syndrome. The eyebrows are usually arched (35/40–88%) and are in continuity with the lateral edges of the nose; this appearance increases with age, and is, in part, the result of trying to raise upper eyelids. Uni- or bilateral ocular colobomata are common (11/40–28%) and may extend from the iris to the macula. Microphthalmia is present in a minority of cases (3/31–10%) and is not related to the extent of the colobomatous fissure. One of the male twins reported by Gearing *et al*<sup>10</sup> developed early onset cataracts, not present in his twin brother. Coloboma is not obviously correlated with CNS malformations.



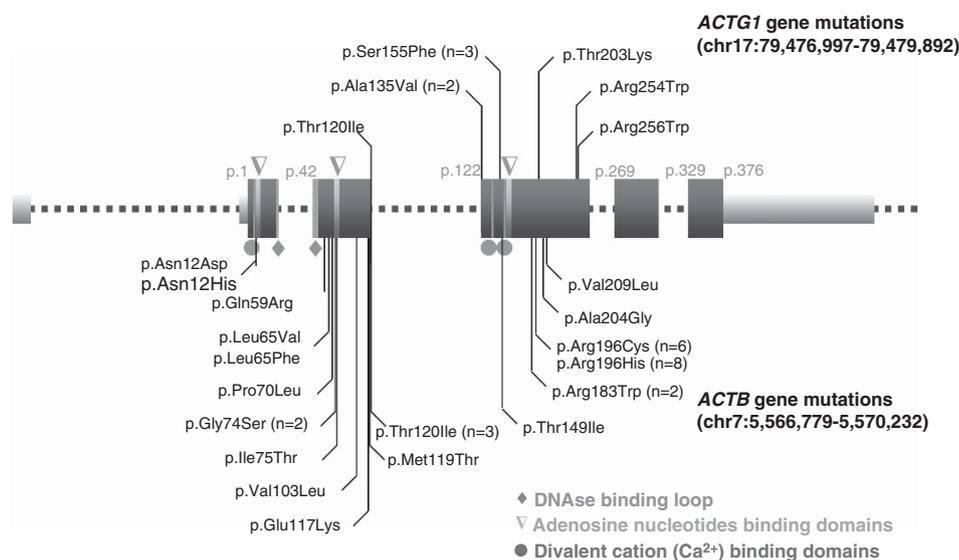

**Figure 1** Mutation spectrum of BWCF syndrome. The scheme takes advantage of the similarity of exon organization and protein sequence. Non-coding exon sequences are narrower and lighter. Functional domains are coded in color (apparent dispersion of each domain explained by 3D configuration). The number of the first aminoacid of each exon, and of the last aminoacid of exon 5 are mentioned. The full colour version of this figure is available at *European Journal of Human Genetics* online.

**Table 2 Clinical manifestations of ACTB and ACTG1 mutations**

<i>Growth and development</i>						
<i>Gene</i>	<i>ACTG1</i>			<i>ACTB</i>		
Patient number	9			33		
Sex ratio	4F/5M			17F/14M		
Mean parental age:father/mother	27/24.75			32.5/29.56		
<i>Growth</i>						
Mean birth weight (g)	3318			2907		
Mean birth weight (Z score)	0.15			-0.69		
Mean birth length (cm)	50			46.67		
Mean birth length (Z score)	0.14			-1.35		
Mean head circumference (cm)	33			32.96		
OFC (Z score)	-1.27			-1.40		
Mean age at last evaluation (years)	19.42			13.36		
Mean height at last evaluation (Z score) ± SD	-0.72 ± 0.63			-1.37 ± 2.16		
Mean OFC at last evaluation (Z score) ± SD	-0.80 ± 1.85			-2.29 ± 1.66		
Mean weight at last evaluation (Z score) ± SD	-0.42 ± 2.48			-0.02 ± 2.69		
<i>Development</i>						
Age at walking (months)	27			31		
Age first words (months)	54			43		
ID (mild/moderate/severe)	2/2/3			7/11/11		
<i>Dysmorphology</i>						
<i>Upper face</i>	<i>ACTG1</i>			<i>ACTB</i>		
	<i>Present</i>	<i>Absent</i>	<i>%</i>	<i>Present</i>	<i>Absent</i>	<i>%</i>
Trigonocephaly/metopic ridge	4	4	0.50	22	10	0.69
Eye coloboma (uni- or bilateral)	3	5	0.38	8	24	0.25
Microphthalmia	1	3	0.25	2	28	0.07
Arched eye brows	6	1	0.86	29	4	0.88
Hypertelorism/telecanthus	7	2	0.78	32	0	1.00
Ptosis	9	0	1.00	28	3	0.90
Long palpebral fissures	7	0	1.00	26	4	0.87
<i>Midface</i>						
Short, upturned nose (in young)	4	1	0.80	22	10	0.69
Large, squared nose tip	6	1	0.86	26	6	0.81
Long philtrum	4	2	0.67	28	4	0.88
Prominent/full/wide cheeks	3	3	0.50	22	12	0.65
<i>Mouth</i>						
Thin upper lip	6	1	0.86	28	3	0.90
Thick/prominent/everted lower lip	5	2	0.71	23	9	0.72
Large/carp mouth	4	3	0.57	26	6	0.81
Cleft lip/palate	1	8	0.16	7	22	0.24
Pointed chin	5	2	0.71	16	16	0.50
Retrognathia	2	4	0.33	15	18	0.45
<i>Ears</i>						
Abnormally shaped ears	6	1	0.86	24	10	0.71
Deafness	3	4	0.43	10	23	0.30
Prominent nasal root on profile	4	1	0.80	18	6	0.75
<i>Neck and trunk</i>						
Short neck/pterygium colli	1	5	0.17	20	11	0.65
Kyphosis/scoliosis	2	3	0.40	13	17	0.43
Pectus	1	3	0.25	14	12	0.54
Heart defect	1	4	0.20	11	20	0.35
<i>Limbs</i>						
Limited extension of knees/elbows	NA	NA		9	20	0.31
Duplicated hallux	0	9	0	3	30	0.09
<i>CNS</i>						
Pachygyria/lissencephaly	8	0	0.89	17	12	0.61
Agenesis of the corpus callosum	3	4	0.43	6	24	0.20
Band heterotopias	0	6	0.00	5	20	0.20
Enlarged ventricles	2	4	0.33	4	20	0.17
Epilepsy	7	1	0.88	13	17	0.43
Mean age at onset (years)	5			6		
Spasticity of lower limbs	NA	NA		7	14	0.33



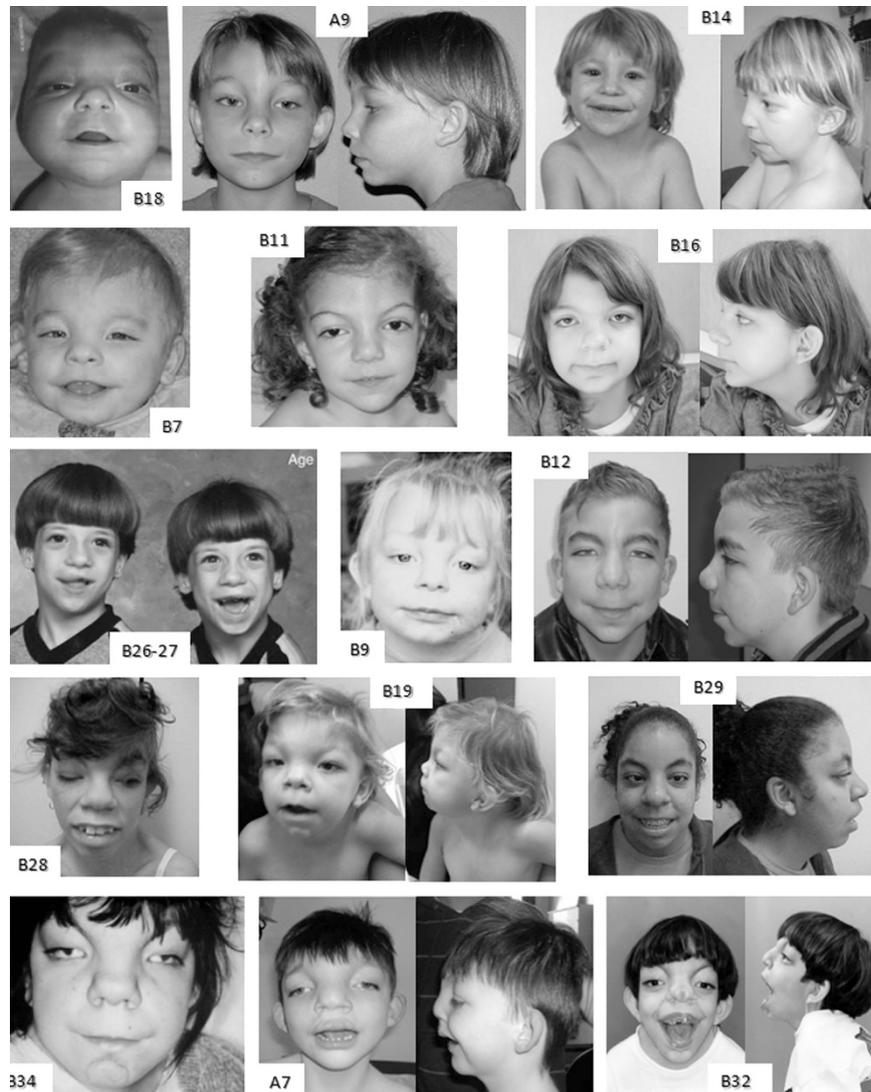

**Figure 2** The spectrum of facial dysmorphism of BWCF. Facial appearance of 15 patients with *ACTG1* (An) or *ACTB* (Bn) mutations, subjectively sorted by gradient of severity. Picture of Patient B32 was previously published.<sup>41</sup>

The ears are often small, posteriorly rotated, sometimes anteverted, with an overfolded, thick helix and a poorly developed antihelix (30/41–73%). They tend to be C or triangular shaped. Some patients have a hearing deficit of variable degree (13/40–33%), which can be progressive. Interestingly, deafness is observed with gain-of-function mutations in both *ACTB* and *ACTG1*, whereas isolated deafness has only been reported with loss-of-function mutations of *ACTG1* (DFNA 20/26-OMIM 604717).

BWCF shows variable muscular involvement, which confirms the involvement of ‘non-muscular’ actins in the development and maintenance of muscle. Reduction of the upper limb girdle muscle bulk variably affects many patients, and contributes to the appearance of narrow, sloping shoulders (Figure 4). This aspect is striking in patients B32 and B22, who had congenital arthrogyposis. Axillary and popliteal pterygia may be present. Many patients have a peculiar stance with dorsal kyphosis, anteverted shoulders and slightly flexed elbows and knees (Figure 4, A1), which may be associated with limited joint movements, and appears to progressively worsen in some. Ambulation becomes difficult in some adults, and may indicate a slowly progressive

myopathic process. Camptodactyly and talipes are reported in patients with severe neurological impairment. Scoliosis is uncommon. The dystonia observed in the twin patients B26 and B27 may be unique. Both also had progressive esophageal achalasia presenting at the age of 2 years, which was surgically corrected in one. No smooth muscle-related problems have been reported in other patients with BWCF.

#### CNS

Psychomotor development in BWCF is highly variable. In children with normal brain architecture, there was motor delay, but otherwise development was only mildly to moderately delayed. Among those with a neuronal migration defect, development is always delayed, from profound ID in the patient with lissencephaly to mild ID in some patients with anterior pachygyria.

The spectrum of CNS anomalies is variable (Figure 5). Structurally, patients with BWCF may have a normal brain or a migration disorder that, in most patients, presents with an anterior to posterior gradient of severity. When present, anomalies range from frontal pachygyria, predominantly central pachygyria to (rarely)



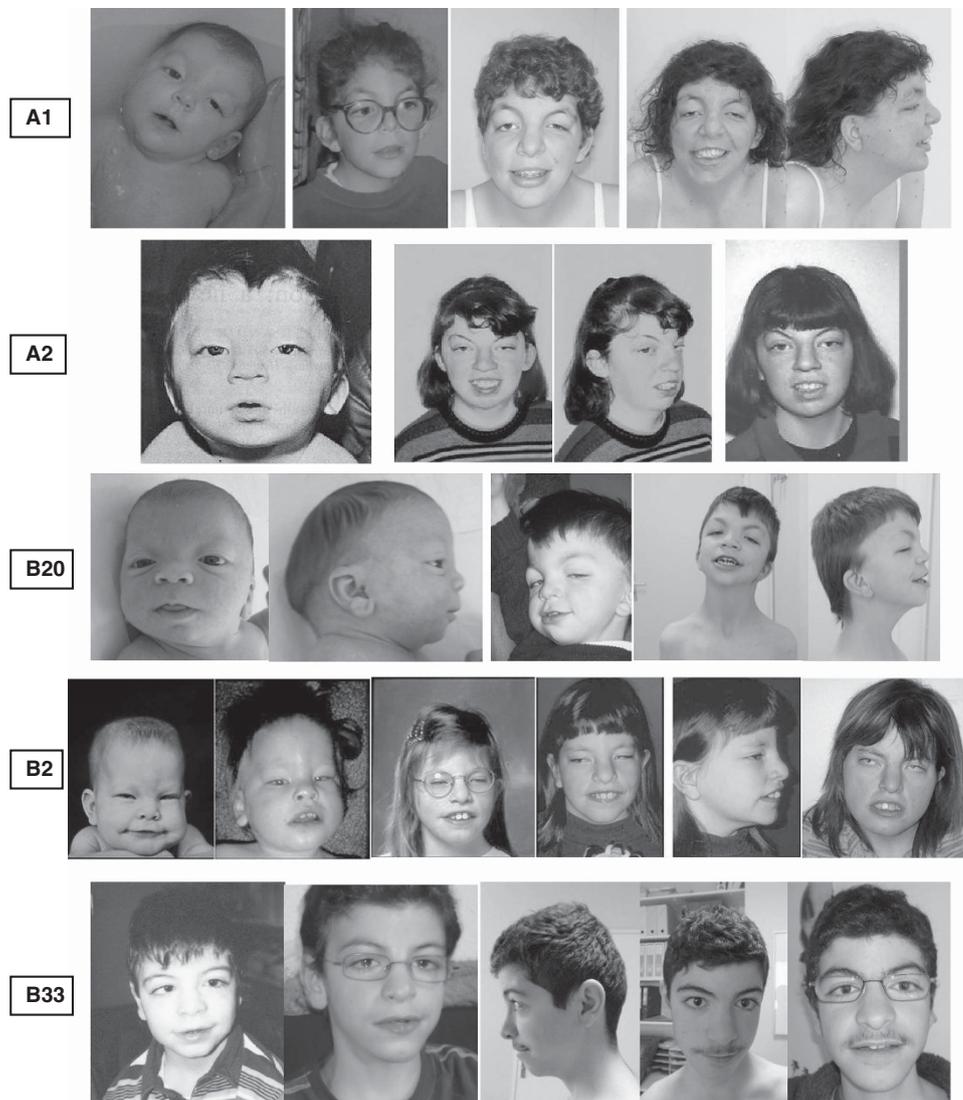

**Figure 3** Evolution of the phenotype with time. Evolution of the facial appearance of five patients with ACTG1 (An) or ACTB (Bn) mutations.

lissencephaly. Subcortical band heteropia was seen in some (6/31–20%). A few periventricular heterotopia may be present. The corpus callosum often appears short and thick. Agenesis of the corpus callosum was seen with or without a cortical malformation in nine patients. The white matter is normal or, rarely, shows delayed myelination. The lateral ventricles may be mildly enlarged. Infratentorial anomalies are not present. Pachygyria/lissencephaly is present in at least 67% and appears more consistent in those with an *ACTG1* mutation (Table 1). No cortical abnormality was reported in 13 patients on neuroimaging (of variable quality) or post mortem (B26 and B27). Head circumference tends to be low normal at birth. Mild postnatal microcephaly is present in about 50%. Spasticity was seen in severe cases.

Epilepsy was common (20/38–53%) but not consistent in patients with pachygyria or other structural cerebral anomalies. This may be related to the age of onset of seizures, which ranged from 2 months to 14 years. The epilepsy was reported as intractable in some individuals. BWCF patients with a normal MRI scan did not have a seizure disorder. Sensorineural deafness was reported in a significant number of individuals. Only a few of

them only had imaging of the inner ear, which demonstrated cochlear malformations in one case.

Neuropathologic investigations have only been performed in patients B26 and B27, who died in their early 20s, and, considering their specific neurological history, we cannot draw general conclusions from their findings. These twins presented with mild developmental delay and developed sensorineural deafness at the age of 4 years. Onset of DOPA-unresponsive dystonia was around 12 years, followed by progressive cognitive decline. The brains were macroscopically unremarkable. Histology showed unusual fibrillary astrocytes in multiple regions and moderate iron accumulation in pallidal and nigral neurons. The most striking feature was extensive aggregation of actin and/or the actin-associated protein actin depolymerizing factor in eosinophilic rod-like structures in neurons of the neocortex and basal ganglia. This neurodegeneration may represent a neuropathologic evolution specifically linked to the p.Arg183Trp mutation. Alternatively, this mutation may be associated with an accelerated degenerative process that could affect other patients at a lower rate. Although some of our patients have lost to a degree their ability to walk, they have not manifested dystonic changes.



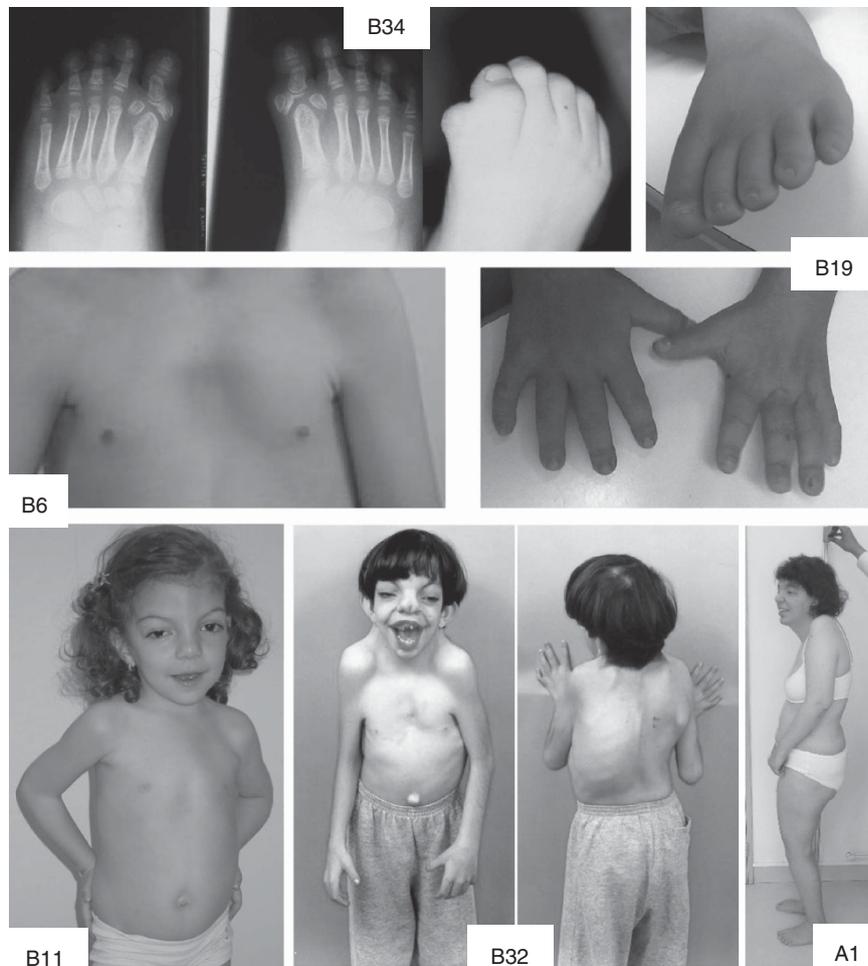

**Figure 4** Non-facial anomalies in BWCF. Patient B34: preaxial polydactyly of feet – Patient B6: pectus excavatum – Patient B19: brachydactyly and nail hypoplasia – Patient B11: Noonan-like appearance of mild BWCF syndrome – Patient B32: severe CFF appearance: note bifid nose, narrow shoulder girdle with hypoplastic muscles webbed neck and severe scoliosis – Patient A1: note typical stance of older BWCF patients, with anteverted shoulders and semiflexed knees.

### Growth and additional malformations

Intrauterine growth is usually normal in BWCF. Moderate short stature is observed in teenagers and adults. This can be exaggerated by orthopedic problems. Patients with a severe phenotype tend to be shorter. Occasional malformations in BWCF include pectus deformities, which contribute to their resemblance to Noonan syndrome. Congenital heart defects (CHD) were present in 12/36 (33%), and included bicuspid aortic valve, mitral valve regurgitation, ventricular septal defect, atrial septal defect and persistent ductus arteriosus; however, no clear CHD pattern emerged. Hydronephrosis (3 patients), horseshoe or ectopic kidneys and renal duplication (four patients), were observed in patients with *ACTB* mutations. Broad thumbs were sometimes mentioned, and duplication of the hallux was present in three CFF3 patients with *ACTG* mutation.

We have few data on prenatal findings. Polyhydramnios and nuchal translucency were reported in some cases.

### Malignancies

A cutaneous lymphoma was diagnosed at the age of 19 years in patient A1 (61458 in<sup>7</sup> and patient 3 in<sup>8</sup>), with a p.Thr120Ile mutation in *ACTG1*. Patient B25, who carries a p.Val209Leu mutation in *ACTB*, developed precursor B-cell acute lymphatic leukemia (ALL) at the age

of 8 years and was treated according to the Dutch Childhood Oncology Group ALL-9 high-risk group protocol. He achieved complete remission and is healthy at the age of 21 years.

## DISCUSSION

### Actins

Protein polymers forming the cytoskeleton include microtubules, actin filaments and intermediate filaments. Actin filaments provide mechanical intracytoplasmic supports, tracks for movements of intracellular components and forces to drive cell movements. They form relatively stable polymers (F-actins or stress fibers) that interact with myosin motor proteins to produce a sliding process at the origin of cytoplasmic movements involved in cell migration, cell shaping, cell division and muscle contraction (myofibrils). Actins may also show fast polymerizing/depolymerizing transition, necessary for adaptive cytoskeleton plasticity. Hundreds of accessory proteins are necessary to maintain the actin monomer pools and regulate actin filaments.<sup>12,13</sup>

The actin gene family consists of six different isoforms with a sequence similarity >93%. Four actins are muscle specific ( $\alpha_{\text{smooth}}$  and  $\gamma_{\text{smooth}}$  actins in smooth muscle,  $\alpha_{\text{cardiac}}$  actin in cardiac and  $\alpha_{\text{skeletal}}$  actin in striated muscles). Only  $\beta_{\text{cyto}}$  and  $\gamma_{\text{cyto}}$  actins are



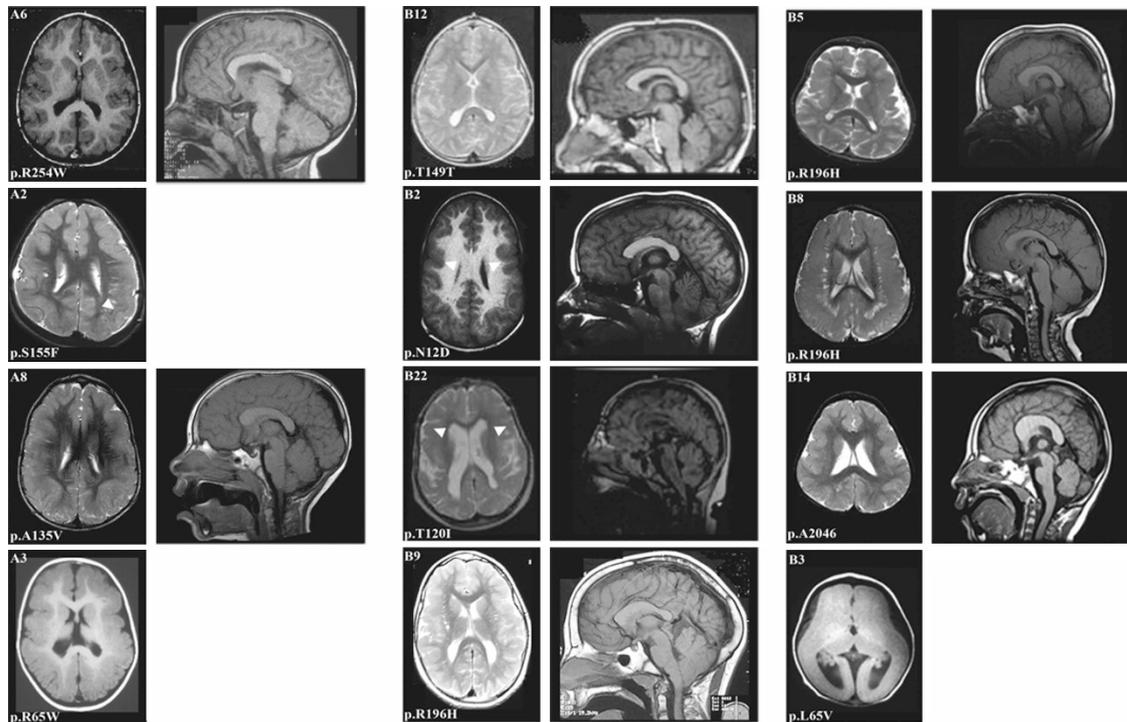

**Figure 5** MRI aspects of BWCFF – ACTB and ACTG1. T1 and T2-weighted axial and T1-weighted sagittal MR images ordered by extent of the cortical malformation. ACTG1: focal (central) pachygyria (A6), pachygyria and posterior subcortical band heterotopia (A2: white arrow) and diffuse pachygyria (A8, A3). Patient B22 also had a number of periventricular nodular heterotopia (see<sup>8</sup>). ACTB: normal cortex (B12), focal (central) pachygyria (B2 B22; white arrows), predominantly frontoparietal pachygyria (B9, B5), diffuse pachygyria (B8, B14), lissencephaly (B3). Note the shortened and thick corpus callosum (B2, B5, B14 and A8).

ubiquitously expressed. They have very similar protein sequences (Figure 1). They differ by only four biochemically similar amino acids within the 10N-terminal residues.<sup>14,15</sup> In contrast, their cDNA sequences differ by more than 11%, resulting in distinct 3D mRNA configurations.

*ACTB* and *ACTG1* are highly expressed in non-muscular tissues and undifferentiated myoblasts, and minimally in differentiated myocytes.<sup>16,17</sup> The two proteins differ significantly by their subcellular localization, as was shown in myoblasts<sup>18</sup> and neurons.<sup>19</sup> They also have different post-translational modifications, for instance arginylation of  $\beta$ -actin, but not of  $\gamma$ -actin.<sup>20</sup> *ACTB* and *ACTG1* can copolymerize easily *in vitro*<sup>14</sup> and are likely to act similarly *in vivo*, at least in lamellipodia.<sup>21</sup> Consequently, *ACTB* and *ACTG1* have both cooperative interactions and partially non-redundant functions.<sup>15,22,23</sup> In muscle tissue, *ACTG* has been shown to have a role in sarcomere assembly.<sup>24</sup> Tissue-specific inactivation of *Actg* in mice does not interfere with embryonic development of the muscles, but mice show muscle weakness with a progressive pattern of muscle fiber necrosis and regeneration, indicating that *Actg* must have a crucial function in the adult skeletal muscle. In the muscle cell lineage, *ACTB* expression is downregulated during muscle maturation, in contrast to *ACTG1*, which remains localized in the sarcolemma of mature skeletal muscle.<sup>25</sup> Conditional muscle KO for *Actg1* results in a progressive centronuclear myopathy.<sup>26</sup>

*ACTB* is deregulated in multiple malignancies including hepatocellular carcinoma, melanoma, ovarian cancers leukemia and lymphoma. The abnormal expression and polymerization of *ACTB* and the resulting changes to the cytoskeleton were shown to be associated with the invasiveness and metastasizing of these cancers.<sup>27</sup> Recurrent somatic *ACTB* mutations were found in 5/55 diffuse large

B-cell lymphomas.<sup>28</sup> This finding is compatible with previous observations, that the cytoskeleton has a pivotal role in regulating the early events of B-cell activation.<sup>29</sup> Actin and actin-related proteins are subunits of the BAF/PBAF (Polybromo-associated- BRG1- or HRBM-associated factors) chromatin remodeling complex (homolog to the SWI/SNF or SWItch/Sucrose Non-Fermentable complex of yeast), which regulates DNA transcription, synthesis and repair. Inactivating mutations in catalytic and regulatory subunits of this chromatin remodeling complex have been identified in human cancers.<sup>30,31</sup> We hypothesize that some actin mutations may be oncogenic by interfering with chromatin remodeling regulation. We screened a cohort of 95 B-cell ALL samples: no somatic *ACTB* mutations were identified, indicating that *ACTB* has at most a marginal role in sporadic hematologic carcinogenesis.

#### Genotype/phenotype correlations

Amino acid changes in *ACTB* and *ACTG1* similarly result in BWCFF, confirming their functional complementarity in developmental pathways. Amino acid 196 in *ACTB* is a hotspot with 14 affected patients in our cohort: eight with an *ACTB* p.Arg196His and six with p.Arg196Cys mutation. Clinical heterogeneity among these patients with an identical molecular defect demonstrate intrinsic phenotypic variation of BWCFF.

If the phenotype is qualitatively identical with both genes, our series suggests that *ACTG1* mutations may have a more central role in neuronal migration, as 8/9 *ACTG1* patients have a migration disorder *versus* one-third of those carrying *ACTB* mutations (Table 2), although this difference does not reach statistical significance due to the small number of *ACTG1* cases. Two patients reported by Di Donato have an analogous p.Thr120Ile mutation in *ACTB* and

*ACGT1*. Considering that the patient with *ACTB* variant was much more affected, and that  $\beta$ -actin-knockout mice die during early embryonic development whereas  $\gamma$ -actin-knockout mice survive, she suggested that *ACTB* mutations may be associated with a more severe phenotype.<sup>8</sup> Indeed, the three most severe cases in our series (B22, B32 and B34) carry the same p.Thr120Ile mutation. This may point even to a more subtle, mutation based genotype/phenotype correlation.

The gain-of-function mechanism of *ACT* mutations in BWCFE also implies that there could be an important mutation-specific variability in the phenotype of actinopathies. The morphology and the F-actin organization in lymphoblastoid cell lines from BWCFE patients with different *ACTB* or *ACTG1* mutations demonstrated distinct abnormal patterns of F-actin organization, suggesting that the morphological impact of missense mutations may differ in a mutation-specific way.<sup>7</sup> The *in vitro* and *in vivo* effects of single mutations have been studied for eight *ACTG1* mutations causing DFNA20/26;<sup>32,33</sup> each mutation leads to specific alteration of the cell morphology, actin polymerization and interaction with the actin-binding proteins. An experiment with two BWCFE-associated *ACTB* mutations (p.Arg196His and p.Asu12Asp) confirmed mutation-specific morphological changes.<sup>7</sup> Procaccio *et al.* showed that p.Arg183Trp affects the ATP-binding pocket resulting in a more stable actin polymer, which is not depolymerized by the severing protein cofilin. This particular mutation may have a functional effect on development similar to other BWCFE variants, but may interfere specifically with another cellular process to explain the dystonia. Johnson *et al.*<sup>9</sup> showed that the *ACTB* p.Glu117Lys variant alters cell adhesion to a fibronectin-coated surface, reduces formation of protrusive structures and modify polymer formation properties.

A p.Glu364Lys mutation has been reported in a patient with intellectual disability, photosensitivity and recurrent infections resulting from the impaired neutrophil chemotactic response.<sup>34</sup> Dymorphology was not addressed. This mutation did not affect *in vitro* actin polymerization. It occurred in a region of the protein important for profilin binding, suggesting that this alteration may have very different physiopathologic consequences. From Nuno's report, it is not possible to determine whether this patient had a phenotype compatible with BWCFE.

### Nosology

Patients with BWCFE exhibit marked phenotypic variability, which probably explains why they were reported as distinct clinical entities before the discovery of actin involvement. Several non-genotyped patients in the literature could have BWCFE,<sup>35–38</sup> one of them carrying an inv(2)(p12q14)mat.<sup>39</sup> FA was originally thought to be a distinct entity,<sup>4</sup> but their patient 1 has the recurrent *ACTB* p.Arg196His mutation (B10), and another FA patient with duplicated halluces<sup>40</sup> had the recurrent *ACTB* mutation p.Arg196Cys (B24). FA appears to represent the aged phenotype of BWCFE with coarsened traits (Figure 4). Fryns–Aftimos' and Der Kaloustian's cases<sup>5</sup> were classified by Winter as CFF3. We have shown here that some CFF3 patients<sup>41,42</sup> carry an *ACTB* mutation.

Cerebro-oculo-facial-lymphatic syndrome,<sup>43</sup> and some patients with normal intelligence reported as Teebi hypertelorism syndrome may have BWCFE.<sup>44</sup> Pashayan *et al.*<sup>45,46</sup> reported a dominant blepharo-naso-facial syndrome: dysmorphology is different but torsion dystonia and deafness represent intriguing similarities with actinopathies.<sup>47</sup> Mutation-negative patient 5 illustrating Kabuki syndrome gene discovery<sup>48</sup> strikingly resembles BWCFE.

Similarities between Noonan syndrome and BWCFE were discussed by Verloes.<sup>49</sup> This diagnosis has been suggested in infancy for several

patients from our series. In mild cases, the facial appearance in infancy (when metopic ridge is absent), chest deformity and nuchal skinfolds or pterygium colli are confounding (cf. B11 or B16).

### CONCLUSION

The story of BWCFE nicely illustrates how new molecular diagnoses are redefining and expanding the clinical spectrum of what we previously consider as distinct syndromes, and how NGS technologies, by unraveling the molecular basis of clinically defined entities, will reorganize nosology for many developmental disorders.

BWCFE is a complex developmental disorder with craniofacial, visceral and muscular involvement due to gain-of-function mutations in *ACTB* and *ACTG1*, illustrating the wide-ranging effect of dysregulating cytoplasmic actin function in cranial neural crest derivatives during development. Although minimal criteria for clinical diagnosis are still difficult to settle, the facial phenotype seems the most reliable handle at all ages. Neural migration defect and ocular colobomata are highly suggestive, but not mandatory. In young patients with mild BWCFE, the Gestalt overlaps with Noonan syndrome (e.g. ptosis, CHD, and pectus) but pulmonary stenosis was not seen in BWCFE. Arched eyebrows and wide but short nose are probably the best handle to differentiate the two syndromes. Coloboma is rarely seen in Noonan syndrome, and neuronal migration defects are not a feature: presence of any of these signs should prompt for *ACT* screening. Euryblepharon may also falsely point to Kabuki syndrome.

The presence of hematologic malignancies in two of our cases (one with a mutation in *ACTG1* and one in *ACTB*) may not be incidental. Although our data set is not large enough to state that BWCFE is associated with an increased tumor risk, there may be predisposition, particularly to hematological malignancies.

We have collected a few convincing BWCFE cases without a variation of the coding sequence of either *ACTB* or *ACGT1*. Considering the number of actin-binding protein partners of these two ubiquitous actins, further genetic heterogeneity of BWCFE is a reasonable hypothesis.

### CONFLICT OF INTEREST

The authors declare no conflict of interest.

### ACKNOWLEDGEMENTS

We would like to thank all the patients and their families for their interest and participation. This work was supported by the Baily Thomas Charitable Fund, UK and the National Institute for Social Care and Health Research (NISCHR), Wales, UK.

### DEDICATION

This paper is dedicated to Professor Michael Baraitser and to the memory of Professor Robin Winter, who first described patients with a condition, which was subsequently named 'Baraitser–Winter syndrome'. Dysmorphology has been vastly enriched by their contributions to this discipline.

- Baraitser M, Winter RM: Iris coloboma, ptosis, hypertelorism, and mental retardation: a new syndrome. *J Med Genet* 1988; **25**: 41–43.
- Ramer JC, Mascari MJ, Manders E, Ladda RL: Syndrome identification # 149: trigonocephaly, pachygyria, retinal coloboma and cardiac defect: a distinct syndrome. *Dysmorph Clin Genet* 1992; **6**: 15–20.
- Ramer JC, Lin AE, Dobyns WD *et al*: Previously apparently undescribed syndrome: shallow orbits, ptosis, coloboma, trigonocephaly, gyral malformations, and mental and growth retardation. *Am J Med Genet* 1995; **57**: 403–409.
- Fryns JP, Aftimos S: New MCA/MR syndrome with distinct facial appearance and general habitus, broad and webbed neck, hypoplastic inverted nipples, epilepsy and pachygyria of the frontal lobes. *J Med Genet* 2000; **37**: 460–462.

- 5 Winter RM: Cerebro-fronto-facial syndrome: three types? *Clin Dysmorphol* 2001; **10**: 79–80.
- 6 Koçak Eker H, Ünal S, Derinkuyu BE, Masliah-Planchon J, Drunat S, Verloes A: Cerebro-fronto-facial syndrome type 3: a clinical presentation of Baraitser-Winter syndrome. *Eur J Med Genet* 2013; **57**: 32–36.
- 7 Riviere JB, van Bon BW, Hoischen A *et al*: *De novo* mutations in the actin genes ACTB and ACTG1 cause Baraitser-Winter syndrome. *Nat Genet* 2012; **44**: S441–S442.
- 8 Di Donato N, Rump A, Koenig R *et al*: Severe forms of Baraitser-Winter syndrome are caused by ACTB mutations rather than ACTG1 mutations. *Eur J Hum Genet* 2013; **22**: 179–183.
- 9 Johnston JJ, Wen KK, Keppler-Noreuil K *et al*: Functional analysis of a *de novo* ACTB mutation in a patient with atypical Baraitser-Winter syndrome. *Hum Mutat* 2013; **34**: 1242–1249.
- 10 Gearing M, Juncos JL, Procaccio V *et al*: Aggregation of actin and cofilin in identical twins with juvenile-onset dystonia. *Ann Neurol* 2002; **52**: 465–476.
- 11 Procaccio V, Salazar G, Ono S *et al*: A mutation of beta-actin that alters depolymerization dynamics is associated with autosomal dominant developmental malformations, deafness, and dystonia. *Am J Hum Genet* 2006; **78**: 947–960.
- 12 Pollard TD, Cooper JA: Actin, a central player in cell shape and movement. *Science* 2009; **326**: 1208–1212.
- 13 Schoenenberger CA, Mannherz HG, Jockusch BM: Actin: from structural plasticity to functional diversity. *Eur J Cell Biol* 2011; **90**: 797–804.
- 14 Bergeron SE, Zhu M, Thiem SM, Friderici KH, Rubenstein PA: Ion-dependent polymerization differences between mammalian beta- and gamma-nonmuscle actin isoforms. *J Biol Chem* 2010; **285**: 16087–16095.
- 15 Dugina V, Zwaenepoel I, Gabbiani G, Clement S, Chaponnier C: Beta and gamma-cytoplasmic actins display distinct distribution and functional diversity. *J Cell Sci* 2009; **122**: 2980–2988.
- 16 Khaïtlina SY: Functional specificity of actin isoforms. *Int Rev Cytol* 2001; **202**: 35–98.
- 17 Kilpinen S, Autio R, Ojala K *et al*: Systematic bioinformatic analysis of expression levels of 17,330 human genes across 9,783 samples from 175 types of healthy and pathological tissues. *Genome Biol* 2008; **9**: R139.
- 18 Hill MA, Gunning P: Beta and gamma actin mRNAs are differentially located within myoblasts. *J Cell Biol* 1993; **122**: 825–832.
- 19 Bassell GJ, Zhang H, Byrd AL *et al*: Sorting of beta-actin mRNA and protein to neurites and growth cones in culture. *J Neurosci* 1998; **18**: 251–265.
- 20 Karakozova M, Kozak M, Wong CC *et al*: Arginylation of beta-actin regulates actin cytoskeleton and cell motility. *Science* 2006; **313**: 192–196.
- 21 Bunnell TM, Burbach BJ, Shimizu Y, Ervasti JM: beta-Actin specifically controls cell growth, migration, and the G-actin pool. *Mol Biol Cell* 2011; **22**: 4047–4058.
- 22 Bulinski JC: Cell biology. Actin discrimination. *Science* 2006; **313**: 180–181.
- 23 Tondeleir D, Vandamme D, Vandekerckhove J, Ampe C, Lambrechts A: Actin isoform expression patterns during mammalian development and in pathology: insights from mouse models. *Cell Motil Cytoskeleton* 2009; **66**: 798–815.
- 24 Lloyd CM, Berendse M, Lloyd DG, Schevzov G, Grounds MD: A novel role for non-muscle gamma-actin in skeletal muscle sarcomere assembly. *Exp Cell Res* 2004; **297**: 82–96.
- 25 Rybakova IN, Patel JR, Ervasti JM: The dystrophin complex forms a mechanically strong link between the sarcolemma and costameric actin. *J Cell Biol* 2000; **150**: 1209–1214.
- 26 Sonnemann KJ, Fitzsimons DP, Patel JR *et al*: Cytoplasmic gamma-actin is not required for skeletal muscle development but its absence leads to a progressive myopathy. *Dev Cell* 2006; **11**: 387–397.
- 27 Guo C, Liu S, Wang J, Sun MZ, Greenaway FT: ACTB in cancer. *Clin Chim Acta* 2013; **417**: 39–44.
- 28 Lohr JG, Stojanov P, Lawrence MS *et al*: Discovery and prioritization of somatic mutations in diffuse large B-cell lymphoma (DLBCL) by whole-exome sequencing. *Proc Natl Acad Sci USA* 2012; **109**: 3879–3884.
- 29 Batista FD, Treanor B, Harwood NE: Visualizing a role for the actin cytoskeleton in the regulation of B-cell activation. *Immunol Rev* 2010; **237**: 191–204.
- 30 Oike T, Ogiwara H, Nakano T, Yokota J, Kohno T: Inactivating mutations in SWI/SNF chromatin remodeling genes in human cancer. *Jpn J Clin Oncol* 2013; **43**: 849–855.
- 31 Miyamoto K, Gurdon JB: Transcriptional regulation and nuclear reprogramming: roles of nuclear actin and actin-binding proteins. *Cell Mol Life Sci* 2013; **70**: 3289–3302.
- 32 Morin M, Bryan KE, Mayo-Merino F *et al*: *In vivo* and *in vitro* effects of two novel gamma-actin (ACTG1) mutations that cause DFNA20/26 hearing impairment. *Hum Mol Genet* 2009; **18**: 3075–3089.
- 33 Bryan KE, Rubenstein PA: Allele-specific effects of human deafness gamma-actin mutations (DFNA20/26) on the actin/cofilin interaction. *J Biol Chem* 2009; **284**: 18260–18269.
- 34 Nuno H, Yamazaki T, Tsuchiya H *et al*: A heterozygous mutation of beta-actin associated with neutrophil dysfunction and recurrent infection. *Proc Natl Acad Sci USA* 1999; **96**: 8693–8698.
- 35 Schaap C, Schrander-Stumpel C, Fryns JP: Opitz C syndrome: on the nosology of mental retardation and trigonocephaly. *Genet Couns* 1992; **3**: 209–215.
- 36 Fryns JP: Previously apparently undescribed syndrome: shallow orbits, ptosis, coloboma, trigonocephaly, gyral malformations, and mental and growth retardation. *Am J Med Genet* 1996; **64**: 521–522.
- 37 Ganesh A, Al-Kindi A, Jain R, Raeburn S: The phenotypic spectrum of baraitser-winter syndrome: a new case and review of literature. *J AAPOS* 2005; **9**: 604–606.
- 38 Shiihara T, Maruyama K, Yamada Y *et al*: A case of Baraitser-Winter syndrome with unusual brain MRI findings: pachygyria, subcortical-band heterotopia, and periventricular heterotopia. *Brain Dev* 2010; **32**: 502–505.
- 39 Pallotta R: Iris coloboma, ptosis, hypertelorism, and mental retardation: a new syndrome, possibly localised on chromosome 2. *J Med Genet* 1991; **28**: 342–344.
- 40 Der Kaloustian VM, Pelletier M, Costa T, Blackston DR, Oudjhane K: A new syndrome with craniofacial and skeletal dysmorphisms and developmental delay. *Clin Dysmorphol* 2001; **10**: 87–93.
- 41 Guion-Almeida ML, Richieri-Costa A: Acrocallosal syndrome: report of a Brazilian girl. *Am J Med Genet* 1992; **43**: 938–941.
- 42 Guion-Almeida ML, Richieri-Costa A: Frontonasal dysplasia, macroblepharon, eyelid colobomas, ear anomalies, macrostomia, mental retardation and CNS structural anomalies: defining the phenotype. *Clin Dysmorphol* 2001; **10**: 81–86.
- 43 Milunsky JM, Capin DM: Cerebro-oculo-facial-lymphatic syndrome. *Clin Genet* 2003; **63**: 1–6.
- 44 Machado-Paula LA, Guion-Almeida ML: Teebi hypertelorism syndrome: additional cases. *Am J Med Genet* 2003; **117A**: 181–183.
- 45 Putterman AM, Pashayan H, Pruzansky S: Eye findings in the blepharo-naso-facial malformation syndrome. *Am J Ophthalmol* 1973; **76**: 825–831.
- 46 Pashayan H, Pruzansky S, Putterman A: A family with blepharo-naso-facial malformations. *Am J Dis Child* 1973; **125**: 389–393.
- 47 Sachdev M, Rastogi A, Singh A *et al*: Phenotypic overlap between Blepharo-naso-facial syndrome and Nablus mask-like syndrome. Report from the first Indian family. *Ophthalmic Genet* 2013; **34**: 65–68.
- 48 Ng SB, Bigham AW, Buckingham KJ *et al*: Exome sequencing identifies MLL2 mutations as a cause of Kabuki syndrome. *Nat Genet* 2010; **42**: 790–793.
- 49 Verloes A: Iris coloboma, ptosis, hypertelorism, and mental retardation: Baraitser-Winter syndrome or Noonan syndrome? *J Med Genet* 1993; **30**: 425–426.
- 50 Bitton N, Alexander S, Ruggiero S, Parameswaran A, Russo A, Ferguson F: Case report: Noonan-like multiple central giant cell granuloma syndrome. *Pediatr Dent* 2012; **34**: 144–147.
- 51 Rossi M, Guerrini R, Dobyns WB, Andria G, Winter RM: Characterization of brain malformations in the Baraitser-Winter syndrome and review of the literature. *Neuropediatrics* 2003; **34**: 287–292.